



OPEN ACCESS

SHORT REPORT

Cerebral microbleeds and the risk of intracerebral haemorrhage after thrombolysis for acute ischaemic stroke: systematic review and meta-analysis

Andreas Charidimou,¹ Puneet Kakar,² Zoe Fox,^{3,4} David J Werring¹

► An additional supplementary figure and supplementary tables 1 to 3 are published online only. To view these files please visit the journal online (<http://dx.doi.org/10.1136/jnnp-2012-303379>).

¹Stroke Research Group, Department of Brain Repair and Rehabilitation, UCL Institute of Neurology and The National Hospital for Neurology and Neurosurgery, Queen Square, London WC1N 3BG, UK

²Department of Stroke Medicine, Imperial College Healthcare, NHS Trust, London, UK

³Biomedical Research Centre, UCL, London, UK

⁴Education Unit, UCL Institute of Neurology, London, UK

Correspondence to

Dr David J Werring, Stroke Research Group, Department of Brain Repair and Rehabilitation, UCL Institute of Neurology and National Hospital for Neurology and Neurosurgery, Box 6, Queen Square, London WC1N 3BG, UK; d.werring@ucl.ac.uk

Received 3 June 2012
Revised 13 August 2012
Accepted 28 August 2012
Published Online First
28 September 2012

ABSTRACT

Background Intracerebral haemorrhage (ICH) remains the most devastating yet unpredictable complication of intravenous thrombolysis for acute ischaemic stroke. We performed a systematic review and meta-analysis, to assess whether the presence of cerebral microbleeds (CMBs) on prethrombolysis MRI scans is associated with an increased risk of ICH.

Methods We searched PubMed for studies assessing ICH risk in patients with acute ischaemic stroke treated with thrombolysis, in relation to the presence of pre-treatment CMBs.

Results We identified five studies including 790 patients and pooled data in a meta-analysis. The CMB (+) versus CMB (−) groups were not significantly different in age, gender or stroke severity. The overall prevalence of CMBs was 135/790 (17.1%). Amongst patients with CMBs, 10/135 (7.4%) experienced a symptomatic ICH after thrombolysis, compared to 29/655 (4.4%) patients without CMBs. The pooled relative risk of ICH was 1.90 (95% CI 0.92 to 3.93; $p=0.082$).

Conclusions The available evidence does not demonstrate a statistically significant increased risk of symptomatic ICH after thrombolysis for ischaemic stroke in patients with CMBs. However, in view of the methodological limitations of the studies included, the clinical relevance of any potential hazard associated with CMBs remains uncertain. Further studies are warranted to evaluate whether the risk of ICH might outweigh the benefit of thrombolysis, especially in patients with multiple lobar CMBs suggestive of cerebral amyloid angiopathy.

INTRODUCTION

Intravenous thrombolysis is the only effective licensed treatment for acute ischaemic stroke. However, the improved outcomes overall come at the cost of a small increase in risk of intracerebral haemorrhage (ICH), the most devastating yet unpredictable complication.¹ Symptomatic ICH occurs in about 2.4–10% of cases within 24–36 h of thrombolysis (depending on the definition used), and may be disabling.^{1,2} Identifying patients at higher risk for ICH following thrombolysis is thus an urgent clinical priority: a reliable and safe way to do this could increase the overall safety profile of this widely used treatment. Markers of increased risk include increasing age, early ischaemic CT changes, high blood pressure, hyperglycaemia, clinical stroke severity as assessed by the National Institute of Health Stroke Scale score on admission, large baseline diffusion lesion volume

and cerebral white matter changes (leukoaraiosis), but there is currently no reliable way to predict severe ICH.¹ Cerebral microbleeds (CMBs)—small perivascular haemorrhages seen as well-demarcated, hypointense, rounded lesions on MRI sequences sensitive to magnetic susceptibility—are a marker of haemorrhage-prone microangiopathies (mainly hypertensive arteriopathy or cerebral amyloid angiopathy (CAA)). Because CMBs are a rather specific marker for previous bleeding from pathologically fragile cerebral small vessels,³ they might help to identify a subpopulation of patients at high risk of clinically significant ICH.⁴ Previous studies have given conflicting results regarding the possible risk of ICH after thrombolysis in individuals with CMBs.^{5,6} We therefore performed a systematic review and meta-analysis to assess the evidence whether the presence of CMBs on pre-thrombolysis MRI scans is associated with an increased risk of ICH.

METHODS

Search strategy and selection criteria

We searched PubMed between 1 January 1995 and 1 February 2012 using the following search terms: ‘microbleed(s)’, or ‘micro(-)h(a)emorrhage(s)’, or ‘gradient-echo’ in association with ‘thromboly*’ or ‘tPA’, or ‘tissue plasminogen activator’. Reference lists from all included articles and the authors’ own files were also searched for relevant publications. Papers not published in English and case reports were excluded. Two authors (AC and PK) identified potentially relevant studies, resolving any uncertainties with a third author (DJW).

Eligibility criteria

Studies were eligible for inclusion if they had assessed ICH risk in patients with acute ischaemic stroke treated with thrombolysis, and quantified this risk in relation to the presence of CMBs on pretreatment MRI scans.

Data extraction

Two authors (AC and PK) went through all articles selected as potentially relevant and extracted data independently. We extracted information on type of study, number and nature of participants (including mean age and sex), MRI parameters, duration of follow-up, number of participants with at least one CMB and number of participants with the outcome event (symptomatic ICH defined according to standard criteria). Consensus was reached by discussion.

Studies were critically appraised against a checklist of key quality indicators with reference to the STROBE (STrengthening the Reporting of OBServational studies in Epidemiology) statement and the ideal characteristics for a study of CMBs⁷ (see online supplementary table S1) (Clearly defined CMB criteria, clear definition of the study population, standardised MRI parameters, clearly defined ICH criteria, awareness of >2 CMB mimics, standardised rating scale or trained observer with reported inter-rater/intra-rater agreement, data on CMB distribution and adjustment for other ICH risk factors).

Meta-analysis

We used a fixed effects model to calculate the pooled relative risk (RR) of symptomatic ICH in patients with versus without CMBs, where weights were calculated using the inverse variance method. We assessed heterogeneity using I-squared and x-squared statistics and through visual inspection of the forest plot. We explored publication bias with the funnel plot. Meta-analyses were performed using Stata 11.2 (StataCorp LP, Texas, USA). We prepared this report with reference to MOOSE (meta-analyses of observational studies) guidelines.⁸

RESULTS

We identified 62 articles in our initial search of PubMed; five studies including a total of 790 patients (135 with CMBs) met our inclusion criteria, and were pooled in a meta-analysis.^{5 6 9-11} One study was excluded¹² because of overlap with a previously published cohort.⁶ A summary of the characteristics of included studies is provided in table 1 and online supplementary tables S2 and S3. There was no evidence of publication bias in the funnel plot (see online supplementary figure S1). The CMB (+) versus CMB (-) groups were not significantly different in age, gender or stroke severity, except that in one study higher age was associated with CMBs.⁶ The overall prevalence of CMBs on pretreatment MRI scans was 17.1%. Amongst patients with CMBs, 10/135 (7.4%) experienced a symptomatic ICH after thrombolysis, compared to 29/655 (4.4%) patients without CMBs; the pooled RR of ICH was 1.90 (95% CI 0.92 to 3.93; $p=0.082$) (figure 1). The results were consistent from study to study ($p=0.800$).

DISCUSSION

Our systematic review and meta-analysis in nearly 800 patients with acute ischaemic stroke shows that the presence of CMBs on a pretreatment MRI scan is not associated with a statistically significant increased risk of symptomatic ICH following thrombolysis. However, there was a trend for a higher ICH risk in those patients with CMBs (pooled RR 1.90; 95% CI 0.92 to 3.93; $p=0.082$).

With the introduction of T2*-weighted gradient-recalled echo (T2*-GRE) and susceptibility-weighted imaging, CMBs are increasingly detected in patients with acute ischaemic stroke.⁴ Evidence suggests that CMBs are a prognostic marker for future ICH risk after stroke.^{13 14} However, only five studies have reported on the risk of ICH following thrombolysis for acute ischaemic stroke in patients screened for CMBs.^{5 6 9-11} Recent studies indicate that the rate of symptomatic thrombolysis-related ICH is increased in the presence of moderate-to-severe leukoaraiosis, implying that cerebral small vessel is a risk factor for ICH.^{15 16} However, leukoaraiosis lacks pathological specificity, by contrast with CMBs, which appear to specifically reflect small areas of haemorrhage from vessels affected by bleeding-prone arteriopathies (mainly hypertensive arteriopathy or CAA).³

Several methodological aspects of the included studies deserve consideration. Importantly, most had a small sample size; only the multicentre BRASIL (bleeding risk analysis in stroke imaging before thrombolysis) study ($n=570$) had more than 100 patients, and hence dominated our meta-analysis.⁶ Furthermore, all studies are subject to selection bias since not all acute stroke patients undergo T2*-GRE, and such patients were excluded.

Imaging parameters varied between studies, which could affect the prevalence of CMBs.^{4 17} In some centres in the BRASIL study⁶ a small proportion of stroke patients had CMBs, and only six patients had five or more CMBs, suggesting that some MRI protocols were not optimal to detect CMBs, which are typically found in about 20–30% of ischaemic stroke patients.⁷ Moreover, the studies did not use standardised rating scales for CMBs, and did not report on ICH risk in relation to CMB number and anatomical location.

Although the outcome definitions for ICH were not standardised among the studies included, all included ICH associated with clinical deterioration and thus likely to be clinically relevant.

A range of different thrombolysis protocols were used (table 1 and online supplementary table S3): for example Kim *et al*⁹ included both intravenous and intra-arterial thrombolysis, but found no statistically significant difference between the groups in haemorrhagic complications.⁹ The study by Derex *et al*¹¹ included two drug doses but found no significant influence of dose on the risk of ICH.

Some studies did not provide full details of some baseline characteristics likely to be important for thrombolysis-related ICH, for example, hyperglycaemia, hypertension, prior use of antiplatelet and anticoagulant medications or recurrent stroke.

CMBs might increase the risk of thrombolysis-related ICH either as the direct source of the ICH, or as a general marker of small vessel fragility. About 20% of patients with acute ischaemic stroke develop new CMBs in the first few days,¹⁸ suggesting an active, diffuse microangiopathy, which with the administration of thrombolysis could cause symptomatic ICH. Since most new CMBs in this study¹⁸ developed in patients with baseline CMBs, prethrombolysis CMBs may be a marker for patients at most risk of symptomatic ICH. However, the free circulating plasma half-life of alteplase is very short (between 4–6 min), and that the exact mechanisms of ICH post-thrombolysis remain uncertain.

Deep CMBs in the basal ganglia and brainstem are most likely related to hypertensive arteriopathy, while multiple strictly lobar CMBs are likely to reflect CAA.⁴ CAA may be a particular risk factor for post-thrombolysis ICHs, which are often lobar, multiple and occur remote from the infarct in around 20% of patients.¹⁹ Pathological studies also support a role of pre-existing CAA: one study reported that 70% of patients with thrombolysis-related ICH had autopsy-proven CAA compared to 22% of unselected ICH patients of similar age.²⁰ Finally, an increased risk of ICH was associated with intravenous thrombolysis in CAA transgenic mice.²¹ Strictly lobar CMBs form an important part of recent diagnostic criteria for CAA,²² so may be of particular prognostic value for ICH, but this has not been addressed by previous studies.

CONCLUSIONS

Our analysis suggests a trend of increased risk of symptomatic ICH after thrombolysis for ischaemic stroke if CMBs are present on pretreatment MRI. Although the risk was not statistically significant at the 0.05 level, the data do not rule out a possible clinically important increased hazard for thrombolysis in

Table 1 Characteristics of included studies

Study	Study design	Patient number (% men)	Mean age (years)	Initial stroke severity (NIHSS)	T2*-GRE MRI parameters			CMBs prevalence (95% CI)	Differences CMBs(+) versus CMBs (–) groups	Thrombolysis (see online supplementary table S3)	FU time (days)	Symptomatic ICH definition	Other risk factors for thrombolysis-related ICH accounted for
					Field strength (Tesla)	Echo time (ms)	Section thickness (mm)						
Fiehler 2007	Prospective, multicentre (13)	570 (–)	69 (59–77)*	13 (IQR:8–17)	–	14–49	5–7	15.1% (9.1 to 19.7%)	No differences in: sex and NIHSS score. Median age (IQR): 72 (65–79) versus 69 (58–77); (p=0.001)	IV tPA within 6 h	10	ICH with worsening of ≥4 points on NIHSS	–
Kim 2006	Retrospective, single centre	65 (57)	67	–	–	30	5	15.7% (8.1 to 26.4%)	Hypertension and age associated with CMBs (p<0.05)	IV tPA within 3 h (n=12); IA UK within 6 h (n=53)	1–3	Symptomatic haemorrhage: any neurological deterioration within the first 48 h that could be attributed to the presence haemorrhage on follow-up MRI	Age, hypertension, diabetes, atrial fibrillation, stroke history, smoking, NIHSS score
Kakuda 2005	Prospective, multicentre (3)	70 (44.3)	70.5	11±9.2/13±9.8 CMB (+)/(–) (mean/SD)	1.5	14–47	5	38.5% (26.7 to 51.4%)	No differences in age, time to treatment, blood pressure, NIHSS, hypertension. Diabetes, dyslipidaemia, smoking	IV tPA within 6 h	30	ICH with worsening of ≥2 points on NIHSS	–
Derex 2004	Retrospective, single centre	44 (–)	63.2+/-14.1	14±5.8 (mean/SD)	1.5	26	5	18.2% (8.2 to 32.7%)	–	IV tPA at two different doses within 7 h	7	ICH with worsening of ≥4 points on NIHSS or ≥1 point on NIHSS consciousness level	Delay to treatment; tPA dose
Kidwell 2002	Retrospective, single centre	41 (–)	–	–	1.5	15	7	12.2% (4.1 to 26.2%)	No differences in age, hypertension, diabetes, hypercholesterolaemia, smoking, and severity of pretreatment neurological deficit.	IV/IA tPA within 3 h; IA UK or tPA mechanical clot disruption during IA thrombolysis	7	ICH with worsening of ≥4 points on NIHSS or ≥1 point on NIHSS consciousness level	Thrombolysis regimen

CMB, cerebral microbleeds; FU, follow-up; GRE, gradient-recalled echo; IA: intra-arterial; ICH, intracerebral haemorrhage; IQR, interquartile range; IV, intravenous; NIHSS, National Institute of Health Stroke Scale; SD, standard deviation; tPA, tissue plasminogen activator.
*Median age (interquartile range)

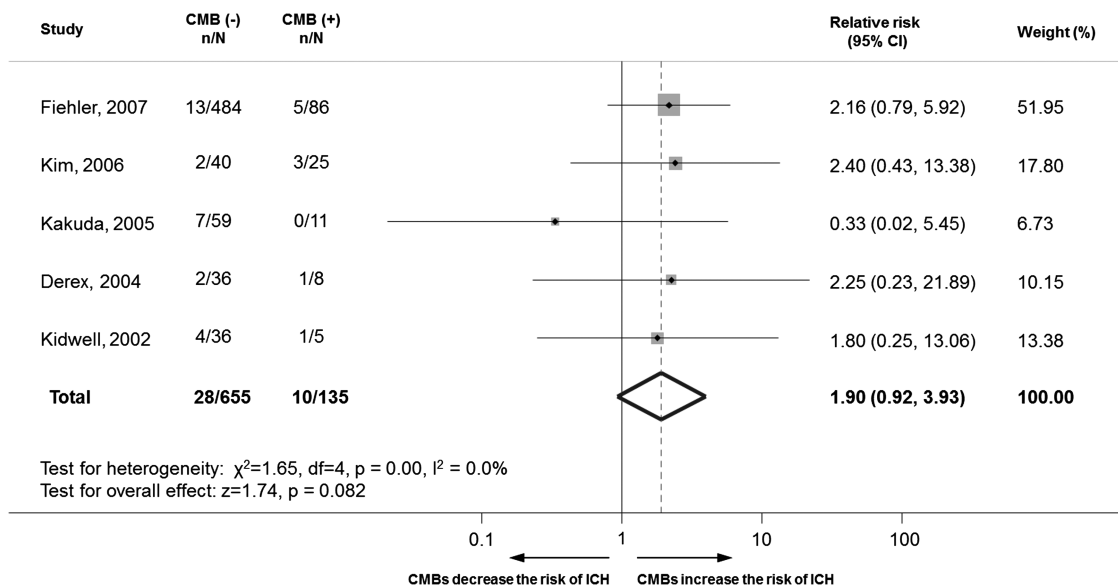

Figure 1 Meta-analysis of the association between intracerebral haemorrhage (ICH) risk in patients with acute ischaemic stroke treated with thrombolysis, in relation to the presence of cerebral microbleeds (CMBs) on pretreatment MRI scans. This figure is only reproduced in colour in the online version.

individuals with CMBs, particularly in view of the significant methodological limitations of included reports. Our data thus reinforce the need for further large multicentre studies (for suggested ideal study characteristics see online supplementary table S1) to evaluate whether the risk of ICH outweighs the benefit of thrombolysis in patients with CMBs, particularly those with multiple lobar CMBs suggestive of CAA.²³

Contributors AC, PK, DJW: study concept and design; AC, PK: acquisition of data; AC, ZF, DJW: analysis and interpretation of data; AC, PK, DJW: drafting of the manuscript; AC, PK, ZF, DJW: critical revision of the manuscript for important intellectual content. ZF, AC: statistical analysis; DJW: study supervision.

Funding AC receives research support from the Greek State Scholarship Foundation, the British Heart Foundation and the Stroke Association; DJW receives research support from the Department of Health/Higher Education Funding Council for England (Clinical Senior Lectureship Award), the British Heart Foundation and the Stroke Association. Part of this work was undertaken at UCLH/UCL that received a proportion of funding from the Department of Health's National Institute for Health Research Biomedical Research Centre's funding scheme.

Competing interests None.

Provenance and peer review Not commissioned; externally peer reviewed.

Open Access This is an Open Access article distributed in accordance with the Creative Commons Attribution Non Commercial (CC BY-NC 3.0) license, which permits others to distribute, remix, adapt, build upon this work non-commercially, and license their derivative works on different terms, provided the original work is properly cited and the use is non-commercial. See: <http://creativecommons.org/licenses/by-nc/3.0/>

REFERENCES

- DereX L, Nighoghossian N. Intracerebral haemorrhage after thrombolysis for acute ischaemic stroke: an update. *J Neurol Neurosurg Psychiatry* 2008;**79**:1093–9.
- Group Nr-PS. Tissue plasminogen activator for acute ischemic stroke. The National Institute of Neurological Disorders and Stroke rt-PA Stroke Study Group. *N Engl J Med* 1995;**333**:1581–7.
- Fazekas F, Kleinert R, Roob G, et al. Histopathologic analysis of foci of signal loss on gradient-echo T2*-weighted MR images in patients with spontaneous intracerebral hemorrhage: evidence of microangiopathy-related microbleeds. *AJNR Am J Neuroradiol* 1999;**20**:637–42.
- Charidimou A, Werring DJ. Cerebral microbleeds: detection, mechanisms and clinical challenges. *Future Neurology* 2011;**6**:587–611.
- Kidwell CS, Saver JL, Villablanca JP, et al. Magnetic resonance imaging detection of microbleeds before thrombolysis: an emerging application. *Stroke* 2002;**33**:95–8.
- Fiehler J, Albers GW, Boulanger JM, et al. Bleeding risk analysis in stroke imaging before thrombolysis (BRASIL): pooled analysis of T2*-weighted magnetic resonance imaging data from 570 patients. *Stroke* 2007;**38**:2738–44.
- Cordonnier C, Al-Shahi Salman R, Wardlaw J. Spontaneous brain microbleeds: systematic review, subgroup analyses and standards for study design and reporting. *Brain* 2007;**130**:1988–2003.
- Stroup DF, Berlin JA, Morton SC, et al. Meta-analysis of observational studies in epidemiology: a proposal for reporting. Meta-analysis Of Observational Studies in Epidemiology (MOOSE) group. *Jama* 2000;**283**:2008–12.
- Kim HS, Lee DH, Ryu CW, et al. Multiple cerebral microbleeds in hyperacute ischemic stroke: impact on prevalence and severity of early hemorrhagic transformation after thrombolytic treatment. *AJR Am J Roentgenol* 2006;**186**:1443–9.
- Kakuda W, Thijs VN, Lansberg MG, et al. Clinical importance of microbleeds in patients receiving IV thrombolysis. *Neurology* 2005;**65**:1175–8.
- DereX L, Nighoghossian N, Hermier M, et al. Thrombolysis for ischemic stroke in patients with old microbleeds on pretreatment MRI. *Cerebrovasc Dis* 2004;**17**:238–41.
- Fiehler J, Siemonsen S, Thomalla G, et al. Combination of T2*W and FLAIR abnormalities for the prediction of parenchymal hematoma following thrombolytic therapy in 100 stroke patients. *J Neuroimaging* 2009;**19**:311–16.
- Soo YO, Yang SR, Lam WW, et al. Risk vs benefit of anti-thrombotic therapy in ischaemic stroke patients with cerebral microbleeds. *J Neurol* 2008;**255**:1679–86.
- Lovelock CE, Cordonnier C, Naka H, et al. Antithrombotic drug use, cerebral microbleeds, and intracerebral hemorrhage: a systematic review of published and unpublished studies. *Stroke* 2010;**41**:1222–8.
- Palumbo V, Boulanger JM, Hill MD, et al. Leukoaraiosis and intracerebral hemorrhage after thrombolysis in acute stroke. *Neurology* 2007;**68**:1020–4.
- Neumann-Haefelin T, Hoelgl S, Berkefeld J, et al. Leukoaraiosis is a risk factor for symptomatic intracerebral hemorrhage after thrombolysis for acute stroke. *Stroke* 2006;**37**:2463–6.
- Gregoire SM, Werring DJ, Chaudhary UJ, et al. Choice of echo time on GRE T2*-weighted MRI influences the classification of brain microbleeds. *Clin Radiol* 2010;**65**:391–4.
- Jeon SB, Kwon SU, Cho AH, et al. Rapid appearance of new cerebral microbleeds after acute ischemic stroke. *Neurology* 2009;**73**:1638–44.
- Ahmed N, Wahlgren N, Grond M, et al. Implementation and outcome of thrombolysis with alteplase 3–4.5 h after an acute stroke: an updated analysis from SITS-ISTR. *Lancet Neurol* 2010;**9**:866–74.
- McCarron MO, Nicoll JA. Cerebral amyloid angiopathy and thrombolysis-related intracerebral haemorrhage. *Lancet Neurol* 2004;**3**:484–92.
- Winkler DT, Biedermann L, Tolnay M, et al. Thrombolysis induces cerebral hemorrhage in a mouse model of cerebral amyloid angiopathy. *Ann Neurol* 2002;**51**:790–3.
- Knudsen KA, Rosand J, Karluk D, et al. Clinical diagnosis of cerebral amyloid angiopathy: validation of the Boston criteria. *Neurology* 2001;**56**:537–9.
- Charidimou A, Gang Q, Werring DJ. Sporadic cerebral amyloid angiopathy revisited: recent insights into pathophysiology and clinical spectrum. *J Neurol Neurosurg Psychiatry* 2012;**83**:124–37.

Supplementary (Online only) material

Supplementary Table 1. Ideal design of an MRI study to investigate whether the presence of cerebral microbleeds on pre-thrombolysis MRI scans is associated with an increased risk of intracerebral haemorrhage.

Study population:

- Clearly defined clinical characteristics and selection criteria
- Representative of the population of patients with acute ischaemic stroke (ideally consecutive cases in centres using MRI routinely for acute stroke assessment)
- Report of number and characteristics of patients excluded
- Adequate sample size to detect an effect of CMBs based on power calculations:
e.g. If it is assumed that 20% of patients have baseline CMBs, then to have power 0.8 ($\alpha=0.05$) to detect the difference in thrombolysis-related ICH rate between CMB(+) and CMB(-) groups, with a relative risk of ICH attributable to the presence of CMBs of 2.0, a sample of 3132 patients would be needed. (calculations performed using Stata 11.2). Realistically this will require large collaborative multicentre studies.

Detection and rating of CMBs:

- Standardized MRI parameters for T2*-GRE or susceptibility-weighted imaging (field strength, echo time, slice thickness, gap, etc.)
- Clear definition of CMBs and mimics
- Use of a standardized CMB rating instrument with clearly defined anatomical regions
- Rating instrument demonstrated to have good inter- and intra-rater reliability
- Trained observers (ideally a single observer for all analysis in a study).
- Classification of CMB distribution (deep versus lobar) and number

Definition of outcome:

- Post-thrombolysis ICH definition criteria and methods and timing of assessment clearly defined
- Clinically relevant definition of post-thrombolysis ICH (e.g. associated with significant clinical deterioration)

Reporting and analysis:

- Results adjusted for confounding from other baseline risk factors known to be associated with thrombolysis-related ICH and CMBs (including age, leukoaraiosis, etc.)
- Results presented according to number and anatomical distribution of CMBs

CMBs= cerebral microbleeds; ICH= Intracerebral haemorrhage

Study	Study size	Clear definition of study population	Standardised MRI parameters	CMB criteria clearly defined	ICH criteria clearly defined	Awareness of >2 CMB mimics	Standardised rating scale or trained observer agreement reported (inter/intra-rater)	Classification of CMB distribution	Results adjusted for other baseline risk factors	No. of quality indicators fulfilled
Fiehler 2007	570	✓	x	✓	✓	✓	✓	x	x	6/9
Kim 2006	65	✓	✓	✓	x	✓	✓	✓	✓	8/9
Kakuda 2005	70	✓	✓	✓	✓	✓	✓	x	x	7/9
Derex 2004	44	✓	✓	✓	✓	✓	✓	x	✓	8/9
Kidwell 2002	41	✓	✓	✓	✓	✓	✓	x	✓	8/9

Supplementary Table 2. Summary of study quality indicators.

CMB= cerebral microbleeds; ICH= intracerebral haemorrhage.

Supplementary Table 3. Details of the thrombolysis treatment protocols of included studies.

Study	Thrombolysis
Fiehler 2007	IV tPA dosage: 0.9 mg/kg bodyweight; maximum dose: 90 mg
Kim 2006	IV tPA within 3 hr of symptom onset (n=12), intraarterial urokinase within 6 hr of symptom onset (n=53). IV tPA dosage: 0.9 mg/kg. Intraarterial urokinase (up to a maximum of 1 million U) was infused at the site of the clot at angiography until recanalization was achieved or the maximum dose was reached.
Kakuda 2005	IV tPA therapy administered to selected ischemic stroke patients within 3 to 6 hours after symptom onset. All patients were treated with 0.9 mg/kg of IV tPA (10% bolus over 1 minute, followed by continuous infusion of the remaining dose over 60 minutes) as quickly as possible following their initial MRI scan, but no later than 6 hours from the onset of their stroke symptoms.
Derex 2004	Intravenous recombinant tPA (alteplase) was given after MRI within 7 h of stroke onset. Patients were randomly assigned either to receive tPA at a dose of 0.9 mg/kg body weight as a constant intravenous infusion over a period of 60 min or tPA at a dose of 0.8 mg/kg body weight as a constant intravenous infusion over a period of 90 min.
Kidwell 2002	Combined intravenous/intra-arterial tPA within 3 hours of symptom onset, or with only intra-arterial thrombolytics within 6 hours from symptom onset for patients with anterior circulation ischemia or 12 hours from symptom onset for patients with posterior circulation ischemia: Combined intravenous/intra-arterial tPA was administered at a dose of 0.6 mg/kg IV, 10% bolus over 1 minute, remaining dose infused over 30 minutes, followed by a 10 mg/h intra-arterial infusion until recanalization was achieved or a maximum intra-arterial dose of 22 mg was reached. ⁷ Pure intra-arterial thrombolysis was administered with either urokinase (up to a maximum of 1 000 000 U) or tPA (generally up to a maximum dose of 22 mg) infused at the site of the clot at the time of angiography until recanalization was achieved or until maximum dose was reached. Gentle mechanical clot disruption was also allowed at the time of the intra-arterial thrombolytic infusion.

IV: intravenous; tPA: tissue plasminogen activator

Supplementary Figure 1. Funnel plot of included studies.

