



Editor's choice  
Scan to access more  
free content

## REVIEW

# A practical approach to diagnosing adult onset leukodystrophies

R M Ahmed,<sup>1</sup> E Murphy,<sup>2</sup> I Davagnanam,<sup>3</sup> M Parton,<sup>4</sup> J M Schott,<sup>1</sup> C J Mummery,<sup>1</sup>  
J D Rohrer,<sup>1</sup> R H Lachmann,<sup>2</sup> H Houlden,<sup>5</sup> N C Fox,<sup>1</sup> J Chataway<sup>6</sup>

► Additional material is published online only. To view please visit the journal online (<http://dx.doi.org/10.1136/jnnp-2013-305888>).

For numbered affiliations see end of article.

## Correspondence to

Dr J Chataway, Department of Neuroinflammation, Queen Square Multiple Sclerosis Centre, National Hospital for Neurology & Neurosurgery and University College London Institute of Neurology, Queen Square, London WC1N 3BG, UK; [jeremy.chataway@udh.nhs.uk](mailto:jeremy.chataway@udh.nhs.uk)

Received 19 September 2013

Revised 4 November 2013

Accepted 19 November 2013

Published Online First

19 December 2013

## INTRODUCTION

The term leukodystrophy refers to a group of conditions that are inherited and involve the progressive destruction or loss of previously acquired myelin.<sup>1</sup> The most commonly reported of these disorders have a metabolic origin and are associated with abnormalities on specialist biochemical testing. Recently, a number of conditions caused by genes coding for proteins not directly involved in metabolic pathways and for which the diagnosis relies directly on gene analysis have also been described. In clinical practice, distinguishing 'classical' inherited leukodystrophies from other causes of white matter disease, including vascular and inflammatory disorders, may not always be straightforward.

Although individually rare, with no single condition having a prevalence of >1 in 20 000, the reported prevalence of adult onset leukodystrophies is rising. This is likely to be related to the increased use of brain MRI and new genetic insights. Collectively their incidence may rival that of multiple sclerosis (MS).<sup>2</sup> Nonetheless, the rarity of each condition and the wide differential means that diagnosis can be challenging and most clinicians will lack experience in the area. Currently, a significant proportion of individuals may remain without a precise diagnosis despite intensive investigations.

Much has been written in the paediatric literature about leukodystrophies,<sup>3</sup> but the adult neurologist, with a new case, is often left with an extensive and detailed table of rare disorders to consider, without an obvious diagnostic pathway to follow. In addition, leukodystrophies that classically present in infancy or childhood may have a very different or attenuated clinical presentation in adulthood, making diagnostic features less familiar. In this review, taking a clinical case as a starting point, we address:

- the most commonly presenting leukodystrophies in adults
- their clinical presentations
- MRI patterns for specific leukodystrophies
- how to investigate leukodystrophies in an adult
- current and future treatment possibilities.

Table 1 summarises the most frequent of the inherited leukodystrophies that have been reported to present in adulthood (age of onset of >16 years). This list is not exhaustive and almost certainly underestimates the true numbers—with more widespread access to genetic testing it is likely that the list of potential diagnoses and actual prevalences will continue to increase.

## CASE STUDY

A middle aged patient presented to an MS clinic with a 2-year history of progressive gait and cognitive difficulties. Two years earlier, the patient had noted dragging of the right leg, difficulty controlling the leg and had had several falls. One year prior, clumsiness and weakness in the right hand had been noted, as well as word finding difficulties, slowness of thought, problems with episodic memory and that their writing and spelling had deteriorated. The patient had a past history of sciatica and long standing depression. The patient's mother had died at 65 years of age after a 5-year decline in gait and cognitive function, with MRI brain showing generalised cerebral atrophy and patchy signal change in the peri-ventricular white matter. The mother had been given a diagnosis of vascular dementia. There was no other family history of neurological or psychiatric illness.

On examination, the patient had broken smooth pursuit eye movements and hypometric saccades. The cranial nerves were intact. The upper limb examination was normal. The lower limb examination showed increased tone and power of 4/5 on the right, with a pyramidal pattern of weakness. The reflexes were brisk throughout, with equivocal plantar responses. The gait was apraxic. On cognitive testing she scored 22/30 on the Mini-Mental State Examination. On neuropsychometric testing, there was evidence for generalised cognitive decline with marked impairments on tests sensitive to frontal and parietal lobe functions.

MRI brain (see online supplementary figure S1) showed extensive white matter change predominantly affecting the frontal lobes with involvement and thinning of the corpus callosum.

## What is the differential diagnosis and which initial investigations should be performed?

With this symptom complex and widespread white matter change on MRI, there are a number of *acquired* conditions that need to be excluded before an inherited leukodystrophy is considered. These include inflammatory, autoimmune, infectious, neoplastic, metabolic, drug and toxic causes. Suggested initial (*Round 1*) investigations are outlined in online supplementary table S1. A very rapid onset and progression over months is much more likely to be acquired than genetic, though cerebral adrenoleukodystrophy (ALD) can present abruptly.



CrossMark

**To cite:** Ahmed RM, Murphy E, Davagnanam I, et al. *J Neurol Neurosurg Psychiatry* 2014;**85**: 770–781.

**Table 1** Leukodystrophies presenting in adulthood

Disorder	Age of onset	Prevalence of adult disease	Ethnic predilection	Inheritance	Useful investigation(s)	Gene(s)
X linked adrenoleukodystrophy adrenomyeloneuropathy (ALD/AMN) <sup>4 5</sup>	Childhood to adulthood	Up to 40/million, adult cerebral ALD accounts for 5% of cases; 15%–20% of heterozygote women are symptomatic		X linked. Female carriers can develop AMN/spastic paraparesis	Very long chain fatty acid levels	ABCD1
Cerebral autosomal dominant arteriopathy with subcortical infarcts and leukoencephalopathy (CADASIL) <sup>6 7*</sup>	Migraine: mean 30 years (range 6–48 years). Ischaemic events: mean 50 years (range 20–70 years)	10–40/million		AD and sporadic	Electron microscopy of skin biopsy	NOTCH3
Globoid cell leukodystrophy (Krabbe disease) <sup>8 9</sup>	Up to 60 years	10/million, 10% adult onset		AR	Galactocerebrosidase (GALC) enzyme activity (leukocytes/fibroblasts)	GALC; PSAP
Metachromatic leukodystrophy (MLD) <sup>10</sup>	Up to 70 years	2/million, 20% adult onset		AR	Arylsulfatase A (ARSA) enzyme activity (leukocytes/fibroblasts)†	ARSA; PSAP
Cerebrotendinous xanthomatosis (CTX) <sup>8 11</sup>	Juvenile to adulthood	2/million		AR	Sterol profile. Urine bile alcohols	CYP27A1
Mitochondrial disorders <sup>12–14*</sup>	Childhood and adulthood —any age	Total prevalence 100–165/million, prevalence of leukoencephalopathy in adults is not known, paediatric literature suggests it is common		Maternal, AD, AR	Lactate (blood/CSF). Mitochondrial respiratory chain enzyme activity	Various
Hereditary diffuse leukoencephalopathy with neuroaxonal spheroids (HDLS) <sup>15</sup>	Mean 40 years (range 15–78 years)	52 cases described in literature, incidence increasing with recent discovery of CSF1R gene		AD and sporadic	Characteristic brain biopsy findings (now superseded by molecular genetic testing)	CSFR1
Adult polyglucosan body disease (APBD) <sup>16</sup>	40–60 years	47 cases	Ashkenazi Jewish	AR	Sural nerve biopsy. Glycogen brancher enzyme (GBE) activity (fibroblasts)	GBE1
Alexander disease <sup>17</sup>	12–62 years	36 cases		AD and sporadic	Characteristic brain biopsy findings (now superseded by molecular genetic testing)	GFAP
Adult onset autosomal dominant leukodystrophy (ADLD) <sup>18 19</sup>	30–50 years	Unknown: at least 27 cases reported in literature		AD		LMNB1
Vanishing white matter disease (VWM) <sup>20</sup>	Mean 30 years (range 16–62 years)	177 cases in total, 25 with onset >16 years		AR		eIF2B 1–5
Cerebral autosomal recessive arteriopathy with subcortical infarcts and leukoencephalopathy (CARASIL) <sup>21*</sup>	20–50 years	Unknown, thought to be rare, 50 cases described thus far	Most reported cases in Japan and China	AR	On brain pathology, CARASIL is characterised by intense arteriolosclerosis without the deposition of granular osmiophilic materials in small arteries and arterioles that is seen in CADASIL	HTRA1
Hexosaminidase A (HEX A) deficiency (GM2 gangliosidosis, adult onset Tay–Sachs disease) <sup>22</sup>	20–40 years	Small case series	64% Jewish origin	AR	β-HEX A enzymatic activity (leukocytes)	HEXA
Megalencephalic leukoencephalopathy with subcortical cysts (MLC) <sup>23</sup>	6 months–50 years	11 cases aged >20 years	Asian-Indian, Turkish	AR		MLC1; HEPACAM
MTHFR deficiency <sup>24</sup>	Any age	Limited case reports		AR	Plasma amino acid profile	MTHFR
α-Mannosidosis <sup>25</sup>	Adolescence, but severe ataxia 30–40 years	Limited case reports		AR	Urine oligosaccharides. Vacuolated lymphocytes. α-Mannosidase enzyme activity (leukocytes)	MAN2B1
Mucopolipidosis type IV <sup>8 26</sup>	Usually infant childhood, 1 case onset 16 years <sup>14</sup>	Late onset reported due to attenuated phenotype	Ashkenazi Jewish	AR		MCOLN1
Adult sialidosis <sup>27</sup>	Usually childhood, but can be 20–30 years	Limited case reports	Finnish	AR	Urine oligosaccharides. Vacuolated lymphocytes. α-Neuroaminidase enzyme activity (fibroblasts)	SLC17A5

Continued

Table 1 Continued

Disorder	Age of onset	Prevalence of adult disease	Ethnic predilection	Inheritance	Useful investigation(s)	Gene(s)
Organic acidurias <sup>28–31</sup> 1) Canavan disease  2) Glutaricacidemia type 1  3) L-2-hydroxyglutaric aciduria 4) 3-Methylglutaconic aciduria type 1	Adolescence to adulthood	Limited case reports		AR	Urine organic acid profile (UOA) ↑ N-acetylaspartic acid (UOA). Aspartoacylase enzyme activity (fibroblasts) ↑ Glutaric acid, 3-OH-glutaric acid (UOA). Acylcarnitine profile ↑ 2-Hydroxyglutaric acid (UOA). ↑ Lysine (CSF) ↑ 3-Methylglutaconate, 3-hydroxyisovaleric acid (UOA)	ASPA  GCDH  L2HGDH AUH
Pelizaeus–Merzbacher disease (PMD) <sup>32–33</sup>	Usually infant–childhood onset, case reports of adult onset up to age 45 years	Limited case reports		X linked. Heterozygote women can develop spastic paraparesis		PLP1
Recessive hypomyelinating leukoencephalopathy (Pelizaeus–Merzbacher-like disease) <sup>34</sup>	Case report of onset age 15 years	Case report		AR		GJC2; HSPD1; AIMP1
Leukoencephalopathy with brainstem and spinal cord involvement and lactate elevation <sup>35</sup>	Usually childhood	Case report		AR	MRS: elevated lactate	DARS2
Polycystic lipomembranous osteodysplasia with sclerosing leukoencephalopathy (Nasu–Hokola disease) <sup>36</sup>	Mean 30 years (range 10–45 years)	33 cases in Japan	Most reported cases in Finland and Japan, but occur worldwide	AR	Imaging of the hand	TYROBP; TREM2
Cockayne Syndrome <sup>37</sup>	Usually infant/childhood. reported adult cases age 40 and 44 years	Overall 1.8–2.7 per million births. Four cases reported with adult onset	Canada (aboriginal residents of Manitoba, Newfoundland), Japan, Middle East and West Asian countries <sup>35</sup>	AR		ERCC6; ERCC8

The most frequently described adult onset inherited leukodystrophies.

\*Not traditionally classified as a classical leukodystrophy.

†ARSA enzyme activity in leukocytes that is 5%–20% of normal controls may be caused by pseudodeficiency. Pseudodeficiency may be difficult to distinguish from true ARSA enzyme deficiency by biochemical testing alone. Therefore, the diagnosis of MLD is usually confirmed by molecular genetic testing of ARSA. Pseudodeficiency alleles are common polymorphisms that result in lower than average ARSA enzyme activity; however, these alleles are reported to still produce sufficient functional enzyme to avoid sulfatide accumulation and thus do not cause MLD in either the homozygous state or the compound heterozygous state with an MLD allele.

AD, autosomal dominant; AR, autosomal recessive; PLP, proteolipid protein.

**Table 2** Clinical features associated with adult onset leukodystrophies

Suggestive presenting features	Leukodystrophy
<b>Visual involvement</b>	
Optic atrophy	Metachromatic leukodystrophy, Krabbe disease, mitochondrial disorders, Pelizaeus–Merzbacher disease
Cortical blindness	Krabbe disease
Retinal degeneration	Krabbe disease, mitochondrial disorders, Cockayne syndrome
Cataracts	Cerebrotendinous xanthomatosis, mitochondrial disorders
Abnormal eye movements/nystagmus	Pelizaeus–Merzbacher disease, Pelizaeus–Merzbacher-like disease
<b>Neurological features</b>	
Peripheral neuropathy	Metachromatic leukodystrophy (but often not seen in adult onset) Cerebrotendinous xanthomatosis Krabbe disease Adult polyglucosan body disease
Cerebellar ataxia	Cerebrotendinous xanthomatosis Alexander disease Adult polyglucosan body disease Vanishing white matter disease
Psychiatric symptoms	Metachromatic leukodystrophy Vanishing white matter disease Cerebral adrenoleukodystrophy Hereditary diffuse leukoencephalopathy with axonal spheroids
Pyramidal weakness/spasticity	Adrenomyeloneuropathy/adrenoleukodystrophy Krabbe disease Cerebrotendinous xanthomatosis Vanishing white matter disease Adult polyglucosan body disease Hereditary diffuse leukoencephalopathy with axonal spheroids
Bulbar dysfunction and palatal myoclonus	Adult onset Alexander disease
Dystonic dyskinetic movement disorder	Glutaricacidemia type 1
Autonomic features	Adult onset autosomal dominant leukodystrophy
Migraine and stroke	CADASIL
<b>Other features</b>	
Primary/secondary amenorrhoea	Vanishing white matter disease
Fractures following minor trauma	Polycystic lipomembranous osteodysplasia with sclerosing leukoencephalopathy (Nasu–Hokola disease)
Macrocephaly	Alexander disease, organic acidurias (Canavan disease, glutaricacidemia type 1, L-2-hydroxyglutaric aciduria), megalencephalic leukoencephalopathy with subcortical cysts
Tendon xanthoma	Cerebrotendinous xanthomatosis

CADASIL, cerebral autosomal dominant arteriopathy with subcortical infarcts and leukoencephalopathy.

### CASE DISCUSSION: ROUND 1 INVESTIGATIONS

In this case, the phenotype was not one of relapsing–remitting MS, but a progressive deterioration, characterised by cognitive involvement over the previous 2 years. While progressive cognitive changes can occur in MS, the rapidity and severity are unusual. There also seems to be a possible dominant or maternal family history, which can occur in MS, but again uncommonly.

The following Round 1 investigations were normal or negative: full blood count, electrolytes, liver function tests; auto-immune and vasculitic screen. CSF examination revealed a mildly elevated protein of 0.58 g/L (normal <0.40 g/L), no white cells and was negative for oligoclonal bands (<5% of cases of MS).<sup>38</sup> Visual evoked potentials showed no abnormalities and nerve conduction studies were normal.

### What other information may be helpful in directing investigations?

**(A) Family history:** This, if present, can be very informative (table 1). In establishing the inheritance pattern of a condition, the occurrence of sporadic cases, non-paternity, misdiagnosis in previous generations/other family members and a varied

phenotypic presentation of the same disorder within a family should be considered.

**(B) Ethnicity:** The ethnic background of the patient may be helpful in focusing investigations (table 1). Conditions such as mucopolidosis, adult onset gangliosidosis and adult polyglucosan body disease are more common in the Ashkenazi Jewish population, whereas megalencephalic leukodystrophy with cysts is more common in those of Asian-Indian or Turkish ethnicity.

**(C) Clinical presentation:** Table 2 details particular clinical presentations that may point to a certain leukodystrophy. Absence of a feature does not however exclude a condition.

**(D) MRI pattern:** Specific changes on brain MRI can have diagnostic utility, but there is considerable overlap among disorders (table 3/figure 1). Table 3 details the MRI findings classically associated with the various leukodystrophies. Figure 1 illustrates the typical site of brain MRI changes for particular conditions. Figures 2 and 3 show brain MRI scans of adult patients with confirmed leukodystrophy. Additional information can be obtained from cervical imaging (eg, spinal cord atrophy seen in adult polyglucosan body disease) as well as cranial imaging and the use of contrast enhancement (eg, Alexander disease). Schiffmann and van der Knapp<sup>39</sup> provide a diagnostic algorithm using MRI for the diagnosis of white matter disorders

**Table 3** Specific MRI findings in leukodystrophies

MRI findings	Leukodystrophy
<b>Pattern of white matter involvement</b>	
Predominantly frontal periventricular	Metachromatic leukodystrophy, hereditary diffuse leukoencephalopathy with neuroaxonal spheroids
Predominantly parietal	Adult onset autosomal dominant leukodystrophy
Predominantly periventricular	Adult polyglucosan body disease
Predominantly posterior	Krabbe disease
Predominantly occipital	X linked adrenoleukodystrophy
Posterior white matter changes progressing anteriorly	X linked adrenoleukodystrophy
Anterior temporal lobe changes	CADASIL, adult polyglucosan body disease (involvement of temporal lobe)
<b>Contrast enhancement</b>	X linked adrenoleukodystrophy, Alexander disease
<b>Sparing of U fibres</b>	Metachromatic leukodystrophy, cerebrotendinous xanthomatosis, adult polyglucosan body disease, Krabbe disease
<b>Involvement of U fibres</b>	L-2-hydroxyglutaric aciduria
<b>Corpus callosum</b>	
Thinning	Adult onset autosomal dominant leukodystrophy, vanishing white matter disease, hereditary diffuse leukoencephalopathy with neuroaxonal spheroids
Hyperintensities	Hereditary diffuse leukoencephalopathy with neuroaxonal spheroids, vanishing white matter disease
Sparing	Cerebrotendinous xanthomatosis, adult polyglucosan body disease (atrophy of corpus callosum can develop late)
<b>Other findings</b>	
Enhancement of corticospinal tracts	Krabbe disease
Cerebellar/brainstem white matter change	Adrenomyeloneuropathy, cerebrotendinous xanthomatosis, Alexander disease
T2 hypointensity of dentate nucleus	Cerebrotendinous xanthomatosis, L-2-hydroxyglutaric aciduria
Atrophy medulla oblongata and upper cervical cord	Alexander disease
Spinal cord atrophy	Adult polyglucosan body disease, adrenomyeloneuropathy
Cystic changes	Vanishing white matter disease, mitochondrial disease
CADASIL, cerebral autosomal dominant arteriopathy with subcortical infarcts and leukoencephalopathy.	

that uses features such as the location of white matter change and the involvement of the peripheral nervous system to aid diagnosis.

Leukodystrophies and other white matter conditions can be misdiagnosed as MS.<sup>40</sup> MRI white matter changes need to be examined closely for any 'red flags' that would not be consistent with a diagnosis of MS and may point towards another diagnosis.<sup>41</sup> These have been suggested by the workshop of the European Magnetic Resonance Network in Multiple Sclerosis<sup>41</sup> to alert clinicians based on imaging findings to consider another diagnosis. They include large lesions with mass effect, ring enhancement and symmetrically distributed lesions. Typically, findings in MS include: preferential involvement of the subcortical U fibres, the corpus callosum, temporal lobes, brainstem and cerebellum. Periventricular areas of T2 high signal are seen in 95% of patients, which may be scattered or confluent. Use of the McDonald 2010 criteria for the diagnosis of MS has been estimated to have an accuracy of 86% and specificity of 93%.<sup>42</sup> In addition, spinal cord involvement may commonly be seen, unlike most genetic leukodystrophies, underscoring the value of cervical MRI. A rare differential diagnosis for MS is retinal vasculopathy with cerebral leukodystrophy, an autosomal dominant condition associated with pseudotumours on imaging, white matter lesions, visual changes and possible systemic findings.<sup>43</sup>

A common cause of white matter change is small vessel cerebrovascular disease. Leukodystrophies, as with the mother of this patient, may be diagnosed as vascular dementia. While small vessel ischaemia can cause very significant white matter change, red flags include: extensive changes in the absence of significant vascular risk factors and the absence of basal ganglia or brain stem involvement. Cerebral amyloid angiopathy can

also lead to white matter changes; here, T2\* or susceptibility weighted imaging can be helpful in demonstrating 'microbleeds' which are typically peripherally located. There have been reports of white matter change particularly involving the parieto-occipital regions in patients with duplication of the amyloid precursor protein.<sup>44</sup> MRI changes of other differential diagnoses include the simultaneous enhancement of lesions and punctiform parenchymal involvement seen in sarcoidosis; mass effect and ring enhancement seen in abscesses; and bilateral non-progressive lesions at the grey-white matter junction in acute demyelinating encephalomyelitis.

#### CASE DISCUSSION: FAMILY HISTORY, ETHNICITY, CLINICAL PHENOTYPE AND MRI PATTERN

Returning to the case study and considering points (A)–(D) above, of particular note is the history of early onset dementia in the patient's mother, although definitive diagnostic information was lacking and there was no suggestion of other family members having been affected. Often the family history is censored or unclear. In this case, the history is consistent with maternal or dominant inheritance (A). From table 1, the four principal leukodystrophies associated with an autosomal dominant inheritance are: hereditary diffuse leukoencephalopathy with neuroaxonal spheroids (HDLs), cerebral autosomal dominant arteriopathy with subcortical infarcts and leukoencephalopathy (CADASIL), Alexander disease and adult onset autosomal dominant leukodystrophy (ADLD). The ethnicity provided no additional information (B). Our case had no features of migraine or stroke-like episodes to suggest CADASIL; no bulbar/pseudobulbar involvement or morphological features (eg, macrocephaly) to suggest Alexander disease; and no autonomic involvement to suggest ADLD (C). The MRI (D), which showed





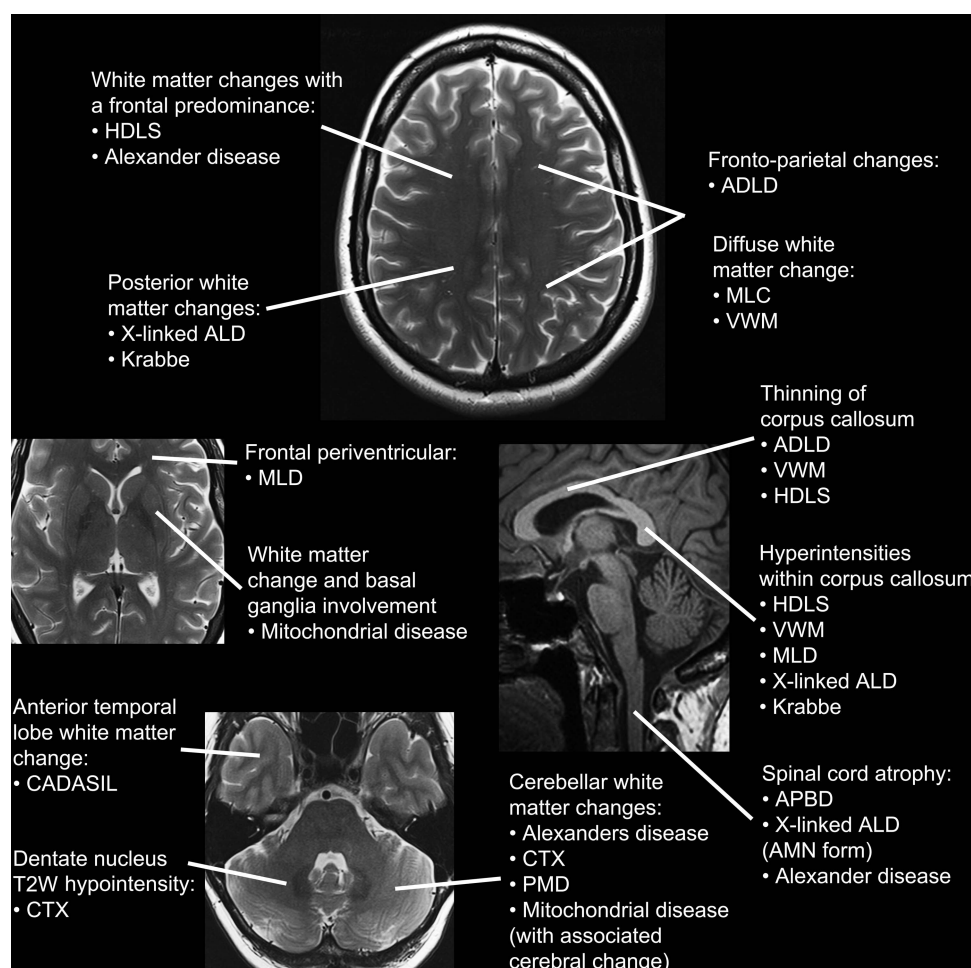

**Figure 1** Schematic illustration of characteristic anatomical distribution of MRI abnormalities on normal MRI sequence panels, clockwise from the top: axial T2-weighted section at the level of the centra semiovale, midline sagittal T1-weighted section through the corpus callosum, brainstem and upper cervical spinal cord, axial T2-weighted section through the temporal poles, cerebellum and dentate nuclei and axial T2-weighted section through the basal ganglia.

widespread white matter change with a frontal predominance and atrophy of the corpus callosum, was most suggestive of HDLS or ADLD. Other leukodystrophies with frontal predominance (table 3) include metachromatic leukodystrophy (MLD); however, this has an autosomal recessive pattern of inheritance.

At this stage, it is appropriate to proceed to more specialist *Round 2* investigations (table 4). From table 1 it can be seen that (fasting) very long chain fatty acid (VLCFA) levels, relevant white cell enzyme activities, cholestanol profile, urine bile alcohols and plasma amino acids should be measured as these will screen for the more common metabolic leukodystrophies. In particular, ALD has the highest prevalence at 40/million apart from the combined mitochondrial disorders, and should be tested early. Before testing, it is advisable to contact the local specialist laboratory to discuss the type of sample required, the optimum timing of samples and the storage/transport conditions required to ensure integrity of the sample for testing.

In order to aid interpretation of the results, the laboratory should be informed of the age of the patient, the age of onset of the symptoms, and a summary of relevant clinical findings and family history. A list of concomitant medications should be given as these may influence some of the analytical measurements or modify metabolic processes.

## CASE DISCUSSION: ROUND 2 INVESTIGATIONS

In our case, VLCFA and white cell enzyme activities were normal. Genetic testing for Alexander disease was negative. Over the next 12 months the patient continued to deteriorate. Discussions were held with the patient's family regarding the possibility of a brain biopsy, principally to exclude the remote chance of an inflammatory disorder, but this was declined. The patient was given a trial of oral steroids, but failed to improve. During this time, mutations in the colony stimulating factor 1 receptor (CSF1R) gene, responsible for HDLS, were identified.<sup>45</sup> Sequence analysis of the patient's DNA subsequently identified a single mutation (E847D) in the CSF1R gene, confirming the diagnosis.

The flow diagram in online supplementary figure S2 summarises the investigative process. If no abnormalities are found on biochemical testing or if a diagnosis not known to be associated with any biochemical findings is suspected, then it may be appropriate to proceed to genetic testing. This may be by a single gene analysis or analysis of a panel of candidate genes, depending on clinical suspicion and/or resources. Some centres may also have access to next generation sequencing technologies such as whole exome sequencing, and it is likely that gene chips which can be designed to detect the genetic defects causing a range of different disorders in parallel, in a cost effective manner, will have a major impact on the diagnosis of these and related conditions.<sup>46</sup> At time of writing, mutation analysis of the



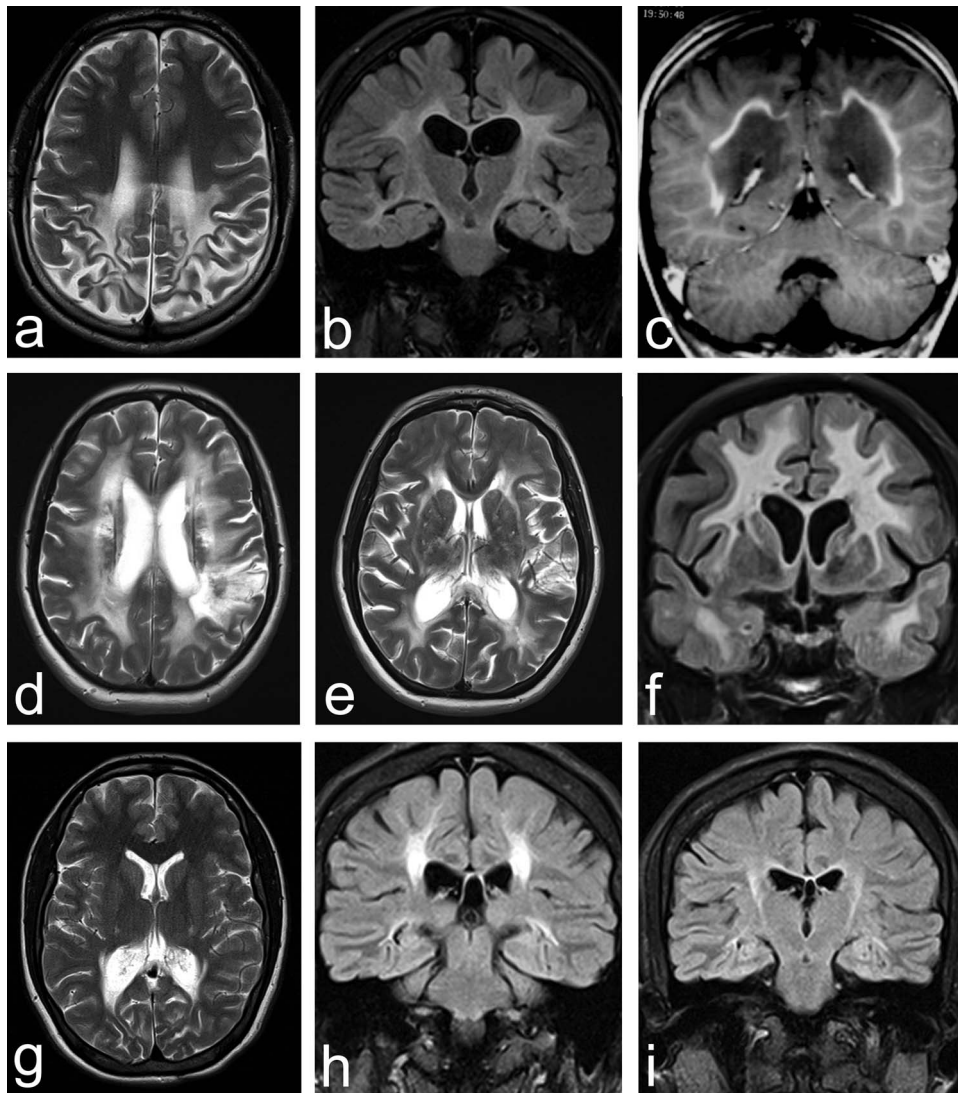

**Figure 2** MRI brain acquisitions of: *X linked adrenoleukodystrophy* on axial T2-weighted (a), coronal FLAIR (b) and coronal postgadolinium contrast (c) sequences showing diffuse white matter signal T2-weighted hyperintensity and volume loss of the posterior frontal, posterior callosal and parieto-occipital regions, extending along the corticospinal tracts through the internal capsules and temporal periventricular white matter. Peripheral enhancement of the parieto-occipital confluent symmetrical signal abnormality is demonstrated. *Cerebral autosomal dominant arteriopathy with subcortical infarcts and leukoencephalopathy* on axial T2-weighted (d, e) and coronal FLAIR (f) sequences showing diffuse symmetrical white matter hyperintensity extending through the external capsules and temporal poles with multiple mature subcortical and a left superior parietal cortical infarcts. *Krabbe disease (globoid cell leukodystrophy)* on axial T2-weighted (g) and coronal FLAIR (h, i) sequences showing posterior periventricular and deep white matter hyperintensity and volume loss involving the corticospinal tracts and splenium of the corpus callosum.

following genes associated with leukodystrophies is available clinically (NHS) within the UK: ABCD1, ARSA, CSA, ERCC6, GALC, GBE1, GFAP, NOTCH3 and PLP1. Further details are available online (<http://ukgtn.nhs.uk/>). Diagnosis of mitochondrial disorders is coordinated via three specialist centres within the UK (<http://www.mitochondrialncg.nhs.uk/>).

#### When should a brain biopsy be considered?

A review of the seven most recent series in evaluating cryptogenic neurological diseases with brain biopsy estimated a yield rate between 29% and 65%.<sup>47</sup> The rate was increased to 78% in the Gilkes *et al*<sup>47</sup> series, by biopsying a radiologically identified lesion, in particular with contrast enhancement. Biopsy not only helps in reaching a diagnosis, but can alter clinical management. Rice *et al*<sup>48</sup> found that management was altered as a result of biopsy in 63% of their cases. The modern risk of stereotactic

brain biopsy has been estimated at 10–20%,<sup>49</sup> with complications including seizures, intracranial infection and haemorrhage, but no long term neurological sequelae. Ideally a panel comprising a neurologist, neurosurgeon and neuroradiologist should discuss the optimal site for biopsy and ensure that the neuropathologist is aware of the clinical phenotype, imaging findings and family history to guide pathological evaluation. Algorithms have been suggested in the literature to aid decision making in presentations such as dementia<sup>49</sup> and cryptogenic neurological conditions,<sup>47–48</sup> but there are none specific to leukodystrophies. We feel that a biopsy in a suspected leukodystrophy should be considered under the following circumstances: the patient is deteriorating and a potentially treatable condition is being considered and/or all other investigations have failed to reach a diagnosis and it could aid in the management of other family members with or at risk of the condition.



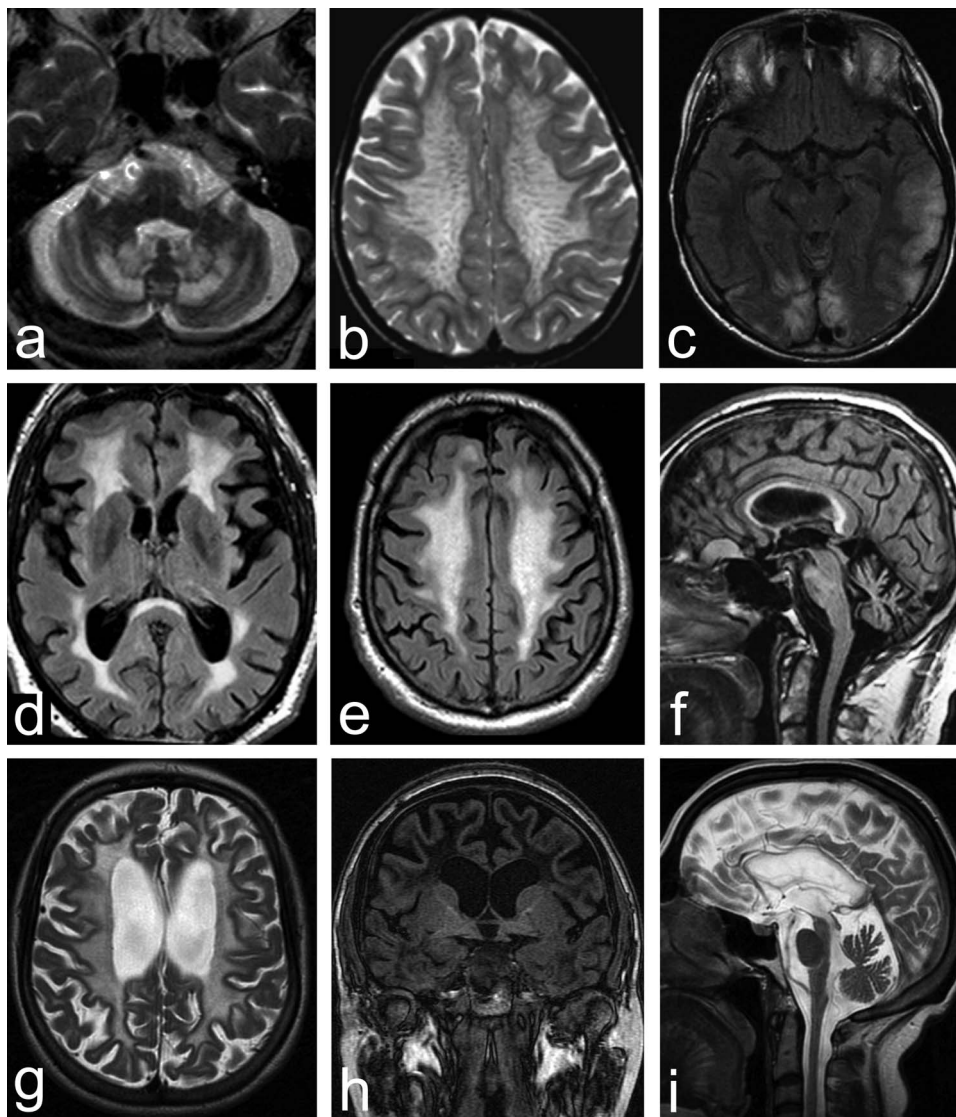

**Figure 3** MRI brain acquisitions of: **cerebrotendinous xanthomatosis** on an axial T2-weighted sequence through the posterior fossa (a) demonstrating white matter signal hypointensity involving the dentate nuclei and surrounding hyperintensity. Note the diffuse volume loss of the cerebellum disproportionate to the visible temporal poles. **Metachromatic leukodystrophy** on an axial T2-weighted sequence through the centra semiovale (b) demonstrating widespread symmetrical white matter signal hyperintensity sparing the subcortical U fibres and radiating transmedullary bands. **Mitochondrial encephalopathy lactic acidosis and stroke-like episodes** on an axial FLAIR sequence (c) demonstrating swelling and patchy hyperintensity of the cortical and subcortical matter of the occipital, right mesencephalic and left lateral temporal regions during an acute stroke-like episode. **Adult polyglucosan body disease** on an axial (d, e) and sagittal (f) FLAIR sequences demonstrating diffuse periventricular and inferior callosal white matter hyperintensity and volume loss. There is similarly cerebellar and spinal cord volume loss. An incidental planum sphenoidale meningioma is present. **Vanishing white matter disease** on axial and sagittal T2-weighted (g, i) as well as coronal T1-weighted (h) sequences demonstrating diffuse white matter T2-weighted hyperintensity and volume loss. Atrophy of the corpus callosum and spinal cord is also present.

### FREQUENTLY DIAGNOSED ADULT ONSET LEUKODYSTROPHIES

We now summarise the clinical presentation and MRI findings for the most frequently diagnosed adult onset leukodystrophies and important non-classical leukodystrophies including CADASIL and mitochondrial conditions. A more detailed discussion of the complexities of mitochondrial disease is beyond the scope of this article, but a number of references are given. When considering a specific leukodystrophy, it should be noted that often the presentation can be non-specific, but certain symptoms and signs and MRI patterns can be used together to help formulate a differential diagnosis and aid investigation.

### X-linked adrenoleukodystrophy (X-ALD)

**Clinical presentation:** Adult onset cerebral ALD usually presents with psychiatric features followed by dementia, ataxia, seizures and death.<sup>2</sup> This may occur on the background of adrenomyeloneuropathy (AMN), a slowly progressive spastic paraparesis, neurogenic bladder and bowel dysfunction, sexual dysfunction and peripheral neuropathy.<sup>50</sup> Adrenal insufficiency is frequently associated. About 20% of female X linked ALD carriers develop symptoms, usually in their fourth decade, of an AMN-like phenotype, but only very rarely do they have adrenal insufficiency.

**MRI features:** White matter abnormalities are usually first seen in occipital regions, with early involvement of the splenium



**Table 4** More specialised Round 2 investigations

Test	Comments
<b>Blood</b>	
Plasma amino acids	Separate sample without delay and freeze for transport or while awaiting analysis. Avoid haemolysis
Very long chain fatty acids	Preferably a preprandial or fasting sample
White cell (leukocyte) enzyme activity	Laboratories may group these tests according to clinical features and so it is essential to provide good clinical details and age of onset of symptoms. A group of enzyme assays can be carried out on a single blood sample which provides both white blood cells and plasma for analysis. If a specific enzyme deficiency is suspected then discuss with your local enzyme laboratory in order to prioritise particular assays. Some enzymes cannot be assayed in leukocytes and skin fibroblasts will be required instead. Depending on the clinical picture and other biochemical results, the enzymes to be assayed include: galactocerebrosidase, arylsulfatase A, $\beta$ -hexosaminidase A, glycogen debrancher enzyme, $\alpha$ -mannosidase and aspartoacylase (table 1)
<b>Cholesterol profile</b>	
<b>Urine</b>	
Organic acids	Random sample, with no preservatives, early morning if possible as it is likely to be a more concentrated sample. List all medications on the request form to aid interpretation. Freeze sample for transport or prolonged storage
Bile alcohols	
<b>Biopsy</b>	
Axillary skin biopsy	Electron microscopy of biopsy helpful in the diagnosis of CADASIL
Sural nerve biopsy	Can be useful in those leukodystrophies associated with peripheral neuropathies, eg, in adult onset polyglucosan body disease intra-axonal polyglucosan bodies are seen. On electron microscopy, these should be located within myelinated nerves
Muscle biopsy	See text for further information
Brain biopsy	See text for further information
CADASIL, cerebral autosomal dominant arteriopathy with subcortical infarcts and leukoencephalopathy.	

of the corpus callosum and posterior limbs of the internal capsule.<sup>50</sup> The changes then progress to involve more anterior regions. In cerebral ALD, contrast enhancement at the periphery of the signal abnormalities is said to be characteristic.<sup>8</sup> In AMN, the posterior limbs of the internal capsules are frequently involved along with cerebellar and brainstem white matter.<sup>51</sup> Spinal cord atrophy may develop. Brain involvement on MRI is very rarely described in women with an ABCD1 mutation. A review of brain MRI imaging in 76 affected women found changes consistent with male patients with cerebral ALD in only two women.<sup>52</sup> Although the authors attempted to exclude other known causes of leukodystrophy at the time, the possibility remains that these changes may in fact have been related to a second undiagnosed condition.

### Cerebral autosomal dominant arteriopathy with subcortical infarcts and leukoencephalopathy (CADASIL)

**Clinical presentation:** Typically, patients present with migraine with a mean age at onset of 30 years;<sup>6</sup> ischaemic events usually have their onset in the late 40s. As microvascular changes

progress, patients develop cognitive and psychiatric symptoms and seizures.

**MRI features:** MRI changes usually precede the onset of other symptoms by 10–15 years. The first changes are nodular white matter lesions in the periventricular areas and in the centrum semiovale. The abnormalities then typically become diffuse, symmetrical, and involve the external capsule and characteristically extend into the anterior temporal lobes to involve the temporal pole—a characteristic but not sensitive feature.<sup>6</sup>

### Krabbe disease

**Clinical presentation:** The adult form (10% of cases) typically presents with pyramidal tract dysfunction and spastic paraparesis.<sup>53–54</sup> Patients can also develop cognitive decline, seizures and cortical blindness.<sup>55</sup> Approximately 20% of patients also have abnormal peripheral nerve electrophysiology, which shows slowing of conduction velocity.<sup>56</sup>

**MRI features:** Posterior predominant white matter changes, with sparing of the U fibres and involvement of the splenium of the corpus callosum, are typically seen. A pattern of radiating stripes of normal signal intensity is seen in the cerebral white matter.<sup>57</sup> T2 hyperintense changes are seen along the corticospinal tracts<sup>58</sup> and the posterior limb of the internal capsule and the pyramidal tracts of the brainstem. On CT, hyperintensities are seen in the thalamus and basal ganglia; it is unclear what these hyperintensities on CT represent, but it has been suggested they may represent minute calcifications.

### Cerebrotendinous xanthomatosis (CTX)

**Clinical presentation:** Typically, patients will present in adolescence with cataracts, but then in adulthood will go on to develop a spastic paraparesis, pyramidal tract signs, cerebellar ataxia, bulbar symptoms and peripheral neuropathy. There may be a childhood history of diarrhoea or failure to thrive. If left untreated, patients can develop progressive dementia and psychiatric symptoms.<sup>59</sup> Patients should be examined for other organ involvement including tendon xanthomata (usually involving the Achilles tendon), osteoporosis,<sup>60</sup> and respiratory, endocrine and liver involvement.<sup>61</sup>

**MRI features:** Non-specific supratentorial atrophy and deep periventricular white matter change can be seen. The U fibres and corpus callosum are spared. The classic picture is high signal intensity within the cerebellar white matter and low signal intensity in the dentate nucleus on T2-weighted imaging.<sup>57</sup>

### Metachromatic leukodystrophy (MLD)

**Clinical presentation:** The adult form accounts for approximately 20% of MLD presentations.<sup>2</sup> The initial symptoms are often psychiatric, followed later by the onset of motor symptoms including spastic paraparesis and cerebellar ataxia,<sup>62</sup> and then intellectual and cognitive decline.<sup>63</sup> Other neurological signs include optic atrophy and dystonia, a demyelinating peripheral neuropathy<sup>62</sup> and late in the disease, seizures.<sup>62</sup>

**MRI features:** These include widespread symmetrical confluent white matter change with a periventricular, frontal predominance. Typically there is a (tigroid) pattern of radiating stripes in the affected white matter. The subcortical U fibres are typically spared. Typically, the corpus callosum is involved early.<sup>57</sup>

### Mitochondrial disorders

White matter involvement is increasingly recognised as a common finding in mitochondrial disorders, both those associated with alterations in mitochondrial DNA, which include

Leigh disease, Kearns Sayer syndrome, mitochondrial encephalopathy lactic acidosis and stroke-like episodes, mitochondrial neurogastrointestinal encephalomyopathy and Leber's hereditary optic neuropathy, as well as those associated with mutations in nuclear DNA (typically in genes of DNA repair proteins), which are transmitted in a Mendelian pattern. While not traditionally classified as a leukodystrophy, these disorders form an important aspect of the differential diagnosis in this context.

**Clinical presentation:** Clinical presentation can occur at any stage of life, and many of these disorders have characteristic features, although most present with multi-system involvement.<sup>64</sup> Although mitochondrial DNA is inherited by a maternal pattern, no family history may be present, new mutations may arise or heteroplasmy (the variation of mitochondria in the same organism) may result in a higher proportion of mutant mitochondrial DNA in one individual compared with the mother (or siblings inheriting the same mutation), such that the disease manifests earlier or with a different phenotype. Interpretation of the inheritance pattern is made even more difficult by disorders that result from mutations in nuclear DNA.

**MRI features:** In each of the specific mitochondrial disorders, specific white matter patterns have been described. Lerman-Sagie *et al*<sup>65</sup> provide a useful review of the different white matter patterns in specific disorders. MRI findings suggestive of a mitochondrial disorder include small cyst-like lesions within the abnormal white matter, involvement of both cerebral and cerebellar white matter, and the combination of both white matter change and bilateral basal ganglia lesions.<sup>65</sup>

**Genetic testing:** The diagnosis of a mitochondrial disorder involves clinical suspicion, laboratory testing and the use of these results to direct genetic testing. In the first instance, the clinical phenotype should be defined using history, examination, neuroimaging, neurophysiology, audiology and cardiology and ophthalmological opinion and investigation. Blood tests measuring lactate and cerebrospinal fluid (CSF) examination should also be performed. The next crucial step is a muscle biopsy for which histochemical studies and biochemical analysis of mitochondrial respiratory chain complexes can be performed. These results can then direct the genetic sequencing analyses performed. McFarland *et al*<sup>64</sup> provide a comprehensive overview and algorithm for genetic testing in mitochondrial disorders.

### Hereditary diffuse leukoencephalopathy with neuroaxonal spheroids (HDLS)

**Clinical presentation:** Patients typically present in adulthood, with personality change, and cognitive impairment, particularly executive dysfunction and memory problems.<sup>66</sup> Patients then go on to develop spasticity, gait problems (these may be an early feature), ataxia and urinary incontinence.

**MRI features:** Typically, patients have non-enhancing, symmetrical white matter T2 hyperintensity with a frontal predominance also involving the precentral and postcentral gyrus, extending from the periventricular and deep regions to subcortical tissues. There may be associated atrophy in the regions of hyperintensity and abnormal signal in the corpus callosum with or without atrophy.<sup>67</sup> The signal abnormalities extend downwards through the posterior limb of the internal capsule into the pyramidal tracts of the brainstem.<sup>57</sup>

### Adult polyglucosan body disease (APBD)

**Clinical presentation:** Patients present with a mixed picture of spastic paraparesis, but also have signs of lower motor neurone involvement, and bladder dysfunction. They can also have cognitive impairment, ataxia and extra-pyramidal signs.

**MRI features:** MRI typically shows diffuse periventricular white matter change involving predominantly the occipital and temporal lobes and the mesencephalon and cerebellum. The white matter changes are most prominent in the periventricular region, posterior limb of the internal capsule and external capsule and spare the U fibres and corpus callosum. In the later stages, thinning of the corpus callosum can develop. There is diffuse cerebral, cerebellar and spinal cord atrophy.<sup>68 69</sup>

### Alexander disease

**Clinical presentation:** In a review of the adult cases reported in the literature (36 cases),<sup>17</sup> the most common presentation was with bulbar dysfunction, pyramidal involvement, cerebellar ataxia and sleep abnormalities. Palatal myoclonus, urinary abnormalities and autonomic dysfunction have also been reported.

**MRI features:** In adult onset disease, there is typically white matter change and atrophy within the medulla oblongata and upper cervical spinal cord. There can be mild to moderate periventricular white matter change, but this is not present in all cases. Other signs suggestive include hyperintensities on T2-weighted images and postcontrast enhancement particularly in patients aged less than 40 years.<sup>70</sup> The MRI findings in adult onset Alexander disease differ from those in the infantile/juvenile form which include: extensive white matter change with frontal predominance, a periventricular rim with high signal on T1-weighted images and low signal on T2-weighted images, abnormalities of the basal ganglia and thalami, brainstem abnormalities and contrast enhancement.<sup>71</sup>

### Adult onset autosomal dominant leukodystrophy (ADLD)

**Clinical presentation:** Typically, patients present in the fourth or fifth decade with autonomic abnormalities, followed by pyramidal symptoms, ataxia and cognitive deterioration.<sup>19</sup>

**MRI features:** Diffuse white matter T2 hyperintensities involving the frontal lobe, parietal lobe and middle cerebellar peduncle. There is atrophy of the brainstem and corpus callosum.

### Vanishing white matter disease (VWM)

**Clinical presentation:** At least 25 adult onset cases have been described in the literature.<sup>20</sup> Features include spasticity, cerebellar signs, seizures and dementia. A third of patients presented with psychiatric symptoms.<sup>20</sup> Female patients can also present with primary or secondary ovarian failure.

**MRI features:** MRI changes are characterised by diffuse T2 hyperintensity and hypointensity with associated cystic change (seen on FLAIR imaging) and atrophy. There is also corpus callosal atrophy and T2 and flair hyperintensities. Atrophy of the cerebellar hemispheres has also been reported, both with and without associated white matter changes.<sup>20</sup> In end stage, vanishing white matter disease cerebral hemispheric white matter may have vanished leaving a ventricular wall and cortex, with little in between.<sup>57</sup>

### Pelizaeus-Merzbacher disease (PMD) and Pelizaeus-Merzbacher-like disease

There are limited case reports in adults; however, Pelizaeus-Merzbacher disease (PMD) is often on the differential diagnosis list due to the common presentation of spastic paraplegia.

**Clinical features:** The adult type may present with a chronic neurological syndrome including tremor, ataxia and dementia.<sup>32</sup> Heterozygote females are usually asymptomatic, but can present with gait abnormalities. There are reports of heterozygote females in their 40s developing clumsiness, excessive falling and gait disturbances (wide based gait), hyper-reflexia, tremor and

extensor plantar responses.<sup>72</sup> Hereditary spastic paraplegia type 2 is clinically distinct from PMD, but is also due to mutations in the proteolipid protein (PLP) gene. Pelizaeus–Merzbacher-like disease is clinically indistinct from PMD; however, patients are negative for the PLP mutation.

**MRI features:** Varying MRI patterns have been reported including diffuse white matter change, both with and without involvement of the corticospinal tracts, and patchy changes involving the cerebral hemispheres.<sup>73</sup>

This review highlights that there are a wide range of leukodystrophies.<sup>57</sup> New genetic findings are being identified with advanced techniques, but many are as yet undiagnosable in life. OMIM<sup>74</sup> is a useful resource for newly characterised leukodystrophies.

### ARE THERE ANY SPECIFIC TREATMENTS FOR ADULT ONSET LEUKODYSTROPHIES?

Support is required for patients and families during the process of making a diagnosis and once it is made. Due to the late onset, many affected patients have already had their own children, and detailed genetic counselling is required to explain the full implications of a particular diagnosis.

The treatment of the leukodystrophies in adulthood is largely supportive. Even if specific treatment is available, by the time a diagnosis is made the condition in many adults may be very advanced. For example, chenodeoxycholic acid has been used as therapy for cerebrotendinous xanthomatosis since 1975. However, after significant neurological disease is established, the effect of treatment is limited and deterioration may continue.<sup>75–76</sup>

Nonetheless, this is a very active area of research and a number of clinical trials are currently underway worldwide. These include haematopoietic stem cell transplant (ALD, MLD, Krabbe disease, Tay–Sachs disease), human placental-derived stem cell transplant (ALD, MLD, Krabbe disease), intrathecal enzyme replacement therapy (MLD), intracerebral gene therapy (MLD), haematopoietic stem cell gene therapy (MLD), allogeneic bone marrow transplant (ALD, MLD, Krabbe disease) and autologous haematopoietic stem cell transplant transduced with ABCD1 lentiviral vector (ALD). Further details can be found on <http://www.clinicaltrials.gov>, but it must be noted that not all studies are recruiting adult patients.

### CONCLUSIONS

Adult onset leukodystrophies represent a highly complex area of adult neurology, compounded by their rarity, with a total prevalence of 300 cases/million. There is a wealth of information on paediatric leukodystrophies, but adult onset cases can be misdiagnosed as atypical MS or young onset vascular or neurodegenerative dementia.<sup>66</sup> In this overview, our aim is to describe a logical approach to the diagnostic process, reducing unnecessary (and expensive) investigations and using selectively the newer genetic advances.

### DATA SHARING STATEMENT

The authors would be happy to be contacted to discuss or see patients with possible adult onset leukodystrophies.

### Author affiliations

<sup>1</sup>Department of Neurodegenerative Disease, Dementia Research Centre, National Hospital for Neurology & Neurosurgery and UCL Institute of Neurology, London, UK

<sup>2</sup>The Charles Dent Metabolic Unit, National Hospital for Neurology & Neurosurgery and UCL Institute of Neurology, London, UK

<sup>3</sup>Lysosomal Department of Neuroradiology, National Hospital for Neurology & Neurosurgery and Brain Repair and Rehabilitation unit UCL Institute of Neurology, London, UK

<sup>4</sup>Queen Square Centre for Neuromuscular Diseases, National Hospital for Neurology & Neurosurgery and UCL Institute of Neurology, London, UK

<sup>5</sup>Department of Molecular Neurosciences, National Hospital for Neurology & Neurosurgery and UCL Institute of Neurology, London, UK

<sup>6</sup>Department of Neuroinflammation, Queen Square Multiple Sclerosis Centre, National Hospital for Neurology & Neurosurgery and UCL Institute of Neurology, London, UK

**Acknowledgements** The authors would like to acknowledge the UK National Institute of Health Research (NIHR) University College London Hospitals Biomedical Research Centres funding scheme, the NIHR Queen Square Dementia Biomedical Research Unit, The Medical research council (MRC) and Wellcome Trust. The Dementia Research Centre is supported by Alzheimer's Research UK, the Brain Research Trust and the Wolfson Foundation.

**Contributors** RA, NF, JC: manuscript concept, manuscript writing and preparation; EM: manuscript writing and preparation; ID: manuscript writing and preparation, figure preparation and radiological input; MP, JS, CM, RL, HH, JR: manuscript writing and preparation.

**Competing interests** None.

**Provenance and peer review** Commissioned; externally peer reviewed.

### REFERENCES

- 1 Renaud DL. Clinical approach to leukoencephalopathies. *Semin Neurol* 2012;32:29–33.
- 2 Costello DJ, Eichler AF, Eichler FS. Leukodystrophies: classification, diagnosis and treatment. *Neurologist* 2009;15:319–28.
- 3 Maria BL, Deidrick KM, Moser H, et al. Leukodystrophies: pathogenesis, diagnosis, strategies, therapies, and future research directions. *J Child Neurol* 2003;18:578–90.
- 4 Moser HW, Mahmood A, Raymond GVC. X linked adrenoleukodystrophy. *Nat Clin Pract Neurol* 2007;3:140–51.
- 5 Van Geel BM, Beman L, Loes DJ, et al. Evolution of phenotypes in adult male patients with x-linked adrenoleukodystrophy. *Ann Neurol* 2001;49:186–94.
- 6 Narayan SK, Gorman G, Kalaria RN, et al. The minimum prevalence of CADASIL in northeast England. *Neurology* 2012;78:1025–7.
- 7 Chabriat H, Joutel A, Dichgans M, et al. CADASIL. *Lancet Neurol* 2009;8:643–53.
- 8 Sedel F, Tourbah A, Fontaine B, et al. Leukoencephalopathies associated with in born errors of metabolism in adults. *J Inher Metab Dis* 2008;31:295–307.
- 9 Wenger DA, Suzuki K, Suzuki Y, et al. Galactosylceramide lipidosis globoid cell leukodystrophy (Krabbe disease). In: Scriver CR, Beaudet AL, Sly WS, et al., eds. *The Metabolic and molecular bases of inherited disease*. 8th edn. New York: McGraw Hill 2001:3669–94.
- 10 Heinisch U, Zlotogora J, Kafert S, et al. Multiple mutations are responsible for the high frequency of metochromatic leukodystrophy in a small geographic area. *Am J Hum Genet* 1995;56:51–7.
- 11 Lorincz MT, Rainer S, Thomas D, et al. Cerebrotendinous xanthomatosis, possible higher prevalence than previously recognized. *Arch Neurol* 2005;62:1459–63.
- 12 Garone C, Tadesse S, Hirano M. Clinical and genetic spectrum of mitochondrial neurogastrointestinal encephalomyopathy. *Brain* 2011;134:3326–32.
- 13 Schaefer AM, McFarland R, Blakely EL, et al. Prevalence of mitochondrial DNA disease in adults. *Ann Neurol* 2008;63:35–9.
- 14 Wong JJC. Mitochondrial syndromes with leukoencephalopathies. *Semin Neurol* 2012;32:55–61.
- 15 Wong JC, Chow TW, Hazrati LN. Adult onset leukoencephalopathy with axonal spheroids and pigmented glia can present as frontotemporal dementia syndrome. *Dement Geriatr Cogn Disord* 2011;32:150–8.
- 16 Savage G, Ray F, Halmagyi M, et al. Stable neuropsychological deficits in adult polyglucosan body disease. *J Clin Neurosci* 2007;14:473–7.
- 17 Pareyson D, Fancelli R, Mariotti C, et al. Adult onset Alexander disease: a series of 11 unrelated cases with review of the literature. *Brain* 2008;131:2321–31.
- 18 Tillema JM, Renaud DL. Leukoencephalopathies in adulthood. *Semin Neurol* 2012;32:85–94.
- 19 Melberg A, Hallberg C, Kalimo H, et al. MR characteristics and neuropathology in adult onset autosomal dominant leukodystrophy with autonomic symptoms. *AJNR Am J Neuroradiol* 2006;27:904–11.
- 20 Labauge P, Horzinski L, Ayrignac X, et al. Natural history of adult onset elf2B related disorders: a multi centric survey of 16 cases. *Brain* 2009;132:2162–9.
- 21 Fukutake T. Cerebral autosomal recessive arteriopathy with subcortical infarcts and leukoencephalopathy (CARASIL): from discovery to gene identification. *J Stroke Cerebrovasc Dis* 2011;20:85–93.
- 22 MaGueen GM, Rosebush PI, Mazurek MF. Neuropsychiatric aspects of the adult variant of Tay Sachs disease. *J Neuropsychiatry Clin Neurosci* 1998;10:10–19.
- 23 Blattner R, Van Moers A, Leegwater PAJ, et al. Clinical and genetic heterogeneity in megalencephalic leukoencephalopathy with subcortical cysts. *Neuropediatrics* 2003;34:215–18.



- 24 Birnbaum T, Blam HJ, Prokisch H, *et al.* Methylenetetrahydrofolate reductase deficiency (homocystinuria type II) as a rare cause of rapidly progressive tetraparesis and psychosis in a previously healthy adult. *J Neurol* 2008;255:1845–6.
- 25 Gutschalk A, Harting I, Cantz M, *et al.* Adult alpha mannosidosis. Clinical progression in the absence of demyelination. *Neurology* 2004;63:1744–6.
- 26 Reis S, Sheffer RN, Merin S, *et al.* Mucopolipidosis type IV; a mild form with late onset. *Am J med genet* 1993;47:392–4.
- 27 Varho T, Jaaskelainen S, Tolonen U, *et al.* Central and peripheral nervous system dysfunction in the clinical variation of Salla disease. *Neurology* 2000;55:99–104.
- 28 Kulkens S, Harting I, Sauer S, *et al.* Late onset neurologic disease in glutaryl- CoA dehydrogenase deficiency. *Neurology* 2005;64:2142–4.
- 29 Owens WE, Okun MS. Dystonia, tremor, and parkinsonism in a 54-year-old man with 2- hydroxyglutaric aciduria. *J Neurol Neurosurg Psychiatry* 2004;75:1362–3.
- 30 Eriquchi M, Mizuta H, Kurohara K, *et al.* 3-methylglutaconic aciduria type 1 causes leukoencephalopathy of adult onset. *Neurology* 2006;67:1895–6.
- 31 Bischof F, Nagele T, Wanders RJ, *et al.* 3 Hydroxy 3- methylglutaryl CoA lyase deficiency in an adult with leukoencephalopathy. *Ann Neurol* 2004;56:727–30.
- 32 Sasaki A, Miyanaoka K, Ototsuji M, *et al.* Two autopsy cases with Pelizaeus-Merzbacher disease phenotype of adult onset, without mutation of proteolipid protein gene. *Acta Neuropathol* 2000;99:7–13.
- 33 Warshawsky I, Rodick RA, Staugaitis SM, *et al.* Primary progressive multiple sclerosis as a phenotype of PLP1 gene mutation. *Ann Neurol* 2005;58:470–3.
- 34 Nezu A, Kimura S, Uehara S, *et al.* Pelizaeus- Merzbacher like disease: female case report. *Rain dev* 1996;18:114–18.
- 35 Tzoulis C, Tran GT, Gjerde IO, *et al.* Leukoencephalopathy with brainstem and spinal cord involvement caused by a novel mutation in the DARS2 gene. *J Neurol* 2012;259:292–6.
- 36 Kaneko M, Sano K, Nakayama J, *et al.* Nasu- Hokola disease: the first case reported by Nasu and review. *Neuropathology* 2010;30:463–70.
- 37 Natale V. A comprehensive description of the severity groups in cockayne syndrome. *Am J Med Genet* 2011;155:1081–95.
- 38 Lourenco P, Shirani A, Saeedi J, *et al.* Oligoclonal bands and cerebrospinal fluid markers in multiple sclerosis: associations with disease course and progression. *Mult Scler* 2013;19:577–84.
- 39 Schiffmann R, van der Knapp MS. An MRI based approach to the diagnosis of white matter disorders. *Neurology* 2009;72:750–9.
- 40 Kohler W. Diagnostic algorithm for the differentiation of leukodystrophies in early MS. *J Neurol* 2008;255:123–6.
- 41 Charil A, Yousry TA, Rovaris M, *et al.* MRI and the diagnosis of multiple sclerosis: expanding the concept of “no better explanation”. *Lancet Neurol* 2006;5:841–52.
- 42 Runia TF, Jafar N, Hintzen RQ. Application of the 2010 revised criteria for the diagnosis of multiple sclerosis to patients with clinically isolated syndrome. *Eur J Neurol* 2013. epub ahead of print.
- 43 Hardy TA, Chataway J. Tumefactive demyelination: an approach to diagnosis and management. *J Neurol Neurosurg Psychiatry* 2013;84:1047–53.
- 44 Cabrejo L, Guyant-Marechal L, Laquerriere A, *et al.* Phenotype associated with APP duplication in five families. *Brain* 2006;129:2966–76.
- 45 Rademakers R, Baker M, Nicholson AM, *et al.* Mutations in the colony stimulating factor 1 receptor (CSF1R) gene cause hereditary diffuse leukoencephalopathy with spheroids. *Nat Genet* 2012;44:200–5.
- 46 Beck J, Pittman A, Adamson G, *et al.* Validation of next-generation sequencing technologies in genetic diagnosis of dementia. *Neurobiol Aging* 2014;35:261–5.
- 47 Gilkes CE, Love S, Hardie RJ, *et al.* Brain biopsy in benign neurological disease. *J Neurol* 2012;259:995–1000.
- 48 Rice CM, Gilkes CE, Teare E, *et al.* Brain biopsy in cryptogenic neurological disease. *British J Neurosurg* 2011;25:614–20.
- 49 Schott JM, Reineiger L, Thom M, *et al.* Brain biopsy in dementia: clinical indications and diagnostic approach. *Acta Neuropathol* 2010;120:327–41.
- 50 Moser HW. Adrenoleukodystrophy: phenotype, genetics, pathogenesis and therapy. *Brain* 1997;120:1485–508.
- 51 Patay Z. Diffusion weighted MR imaging in leukodystrophies. *Eur Radiol* 2005;15:2284–303.
- 52 Fatema A, Barker PB, Ulug AM, *et al.* MRI and proton MRSI in women heterozygote for adrenoleukodystrophy. *Neurology* 2003;60:1301–7.
- 53 Wegner DA, Rafi MA, Luzzi P. Molecular genetics of Krabbe disease (globoid cells=leukodystrophy): diagnostic and clinical implications. *Hum Mutat* 1997;10:268–79.
- 54 Barone R, Bruhl K, Stoeter P, *et al.* Clinical and neuroradiological findings in classic infantile and late onset globoid- cell leukodystrophy (Krabbe disease). *Am J Med Genet* 1996;63:209–17.
- 55 Wenger DA, Rafi MA, Luzzi P, *et al.* Krabbe disease: genetic aspects and progress towards therapy. *Mol Genet Metab* 2000;70:1–9.
- 56 Husain AM, Altuwaijri M, Aldosari M. Krabbe disease: neurophysiologic studies and MRI correlations. *Neurology* 2004;63:617–20.
- 57 Van der Knapp MS, Valk J, eds *Magnetic resonance of Myelination and Myelin Disorders*. 3rd ed. Berlin: Springer, 2005.
- 58 Farina L, Bizzi A, Finocchiaro G, *et al.* MR imaging and proton MR spectroscopy in adult krabbe disease. *AJNR Am J Neuroradiol* 2000;21:1478–82.
- 59 Federico A, Dotti MT. Cerebrotendinous xanthomatosis: clinical manifestations, diagnostic criteria, pathogenesis and therapy. *J Child Neurol* 2003;18:633–8.
- 60 Federico A, Dotti MT, Lore Nutti R. Cerebrotendinous xanthomatosis: pathophysiological study on bone metabolism. *J Neurol Sci* 1993;115:67–70.
- 61 Verriss A, Hoefsloot LH, Steenbergen GC, *et al.* Clinical and molecular genetic characteristics of patients with cerebrotendinous xanthomatosis. *Brain* 2000;123:908–19.
- 62 Hageman AT, Gabreels FJ, De Jong JG, *et al.* Clinical symptoms of adult metachromatic leukodystrophy and arylsulfatase A pseudodeficiency. *Arch Neurol* 1995;52:408–13.
- 63 Mahmood A, Berry J, Wenger DA, *et al.* Metachromatic leukodystrophy: a case of triplets with the late infantile variant and a systematic review of the literature. *J Child Neurol* 2010;25:572–80.
- 64 McFarland R, Taylor RW, Turnbull DM. A neurological perspective on mitochondrial disease. *Lancet Neurol* 2010;9:829–40.
- 65 Lerman-Sagie T, Leshinsky-Silver E, Waternberg N, *et al.* White matter involvement in mitochondrial diseases. *Mol Genet Metab* 2005;84:127–36.
- 66 Sundal S, Lash J, Aasly J, *et al.* Hereditary diffuse leukoencephalopathy with axonal spheroids (HDLS): a misdiagnosed disease entity. *J Neurol Sci* 2012;314:130–7.
- 67 Sundal C, Van Gerpen JA, Nicholson A, *et al.* MRI characteristics and scoring in HDLS due to CSF1R gene mutation. *Neurology* 2012;79:566–74.
- 68 Ziemssen F, Sindern E, Schroder JM, *et al.* Novel missense mutations in the glycogen branching enzyme gene in adult polyglucosan body disease. *Ann Neurol* 2000;47:536–40.
- 69 Mochel F, Schiffmann R, Steenweg ME. Adult Polyglucosan body disease. Natural history and key magnetic resonance imaging findings. *Ann Neurol* 2012;72:433–41.
- 70 Farina L, Pareyson D, Minati L, *et al.* Can MR imaging diagnose adult onset alexander disease. *AJNR Am J Neuroradiol* 2008;29:1190–6.
- 71 Van der Knaap MS, Naidu S, Breiter SN, *et al.* Alexander disease: diagnosis with MR imaging. *AJNR Am J Neuroradiol* 2001;22:541–52.
- 72 Marble M, Voeller KS, May MM, *et al.* Pelizaeus-Merzbacher syndrome: neurocognitive function in a family with carrier manifestations. *Am J Med Genet* 2007;143A:1442–7.
- 73 Nezu A, Kimura S, Takeshita S, *et al.* An MRI and MRS Study of Pelizaeus-Merzbacher Disease. *Paediatr Neurol* 1998;18:334–7.
- 74 *Online Mendelian Inheritance in Man, OMIM®*. Baltimore, MD: McKusick-Nathans Institute of Genetic Medicine, Johns Hopkins University, 2013. <http://omim.org/>
- 75 Donaghy M, King RH, Mckernan RO, *et al.* Cerebrotendinous xanthomatosis: clinical, electrophysiological and nerve biopsy findings, and response to treatment with chenodeoxycholic acid. *J Neurol* 1990;237:216–19.
- 76 Yahalom G, Tsabari R, Molshatzki N, *et al.* Neurological outcome in cerebrotendinous xanthomatosis treated with chenodeoxycholic acid: early versus late diagnosis. *Clin Neuropharmacol* 2013;36:78–83.